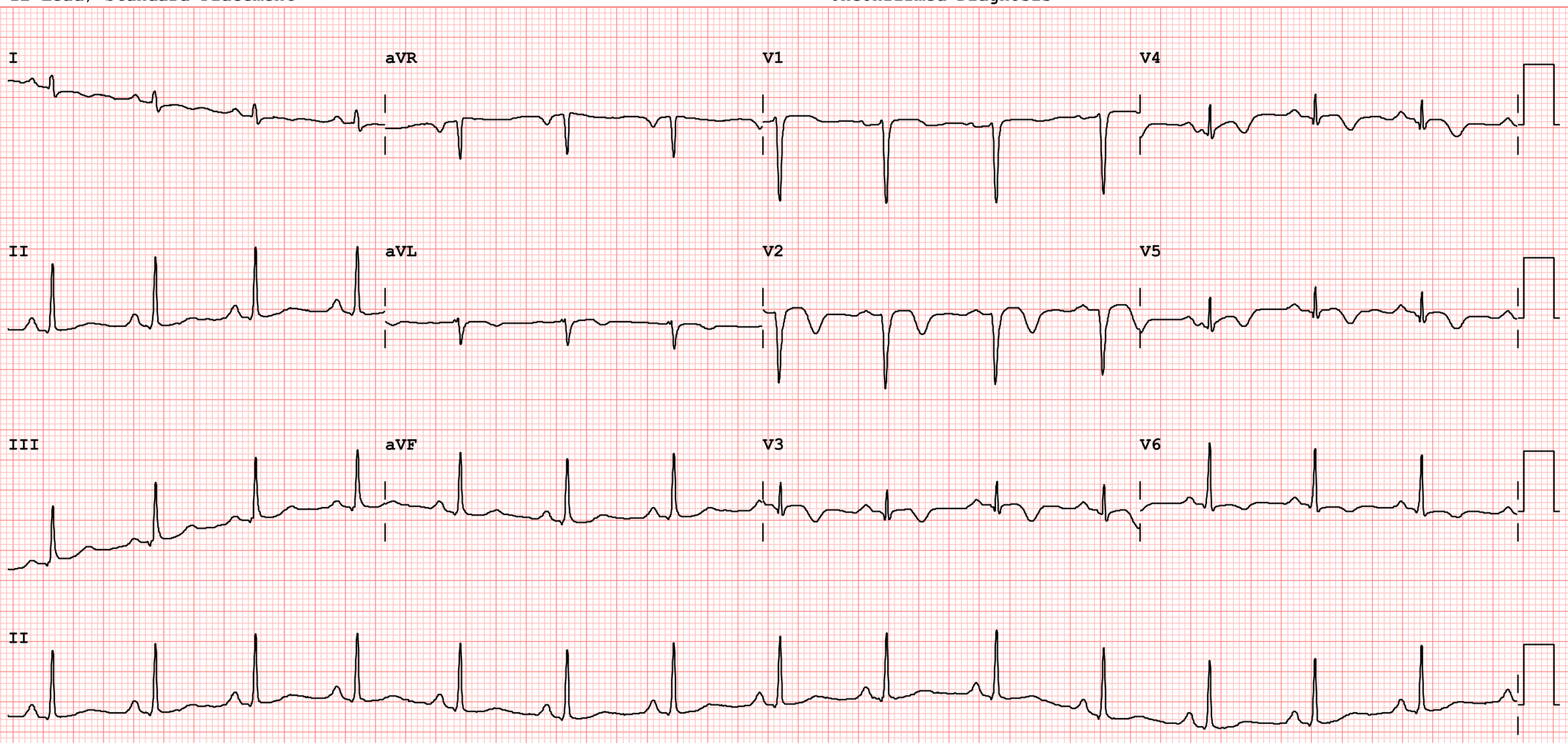
BEMBERI RAMESH 30/08/2024 11:22:16

45 Years Male SRINIVASA HEART CENTRE,HNK,WGL.

Rate	86	. SINUS RHYTHM.....normal P axis, V-rate 50- 99
RR	698	. NONSPECIFIC INTRAVENTRICULAR CONDUCTION DELAY.....QRSd >115mS, not LBBB/RBBB
PR	158	. ANTEROSEPTAL INFARCT, AGE INDETERMINATE.....Q >35mS, T neg, V1-V2
QRSD	122	. BASELINE WANDER IN LEAD(S) I,III,aVL
QT	359	
QTcB	430	
QTcF	405	
--AXIS--		
P	75	
QRS	79	
T	79	

- ABNORMAL ECG -

12 Lead; Standard Placement Unconfirmed Diagnosis



Device: Speed: 25 mm/sec Limb: 10 mm/mV Chest: 10.0 mm/mV F 60~ 0.15-150 Hz 100B CL P?